



Carotid Duplex Report

Patient Name: JAMES, EDDIE
DOB: 26-Jul-69

Physician: RASTOGI
Exam Date: 3-Aug-23

Right	ICA	CCA
*PSV:	59	73
*EDV:	20	11
RICA STENOSIS:	< 20%	

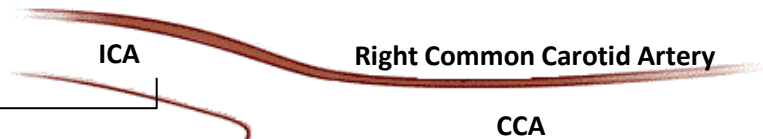

Left	ICA	CCA
*PSV:	49	104
*EDV:	19	16
LICA STENOSIS:	< 20%	

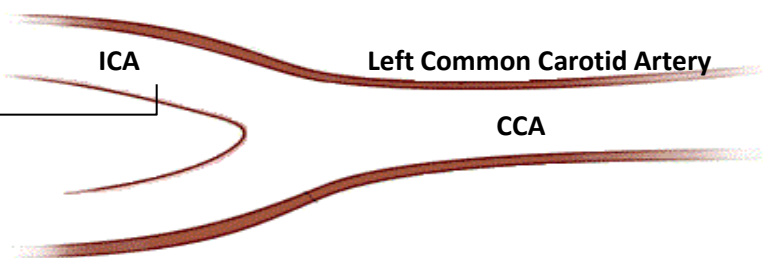

Left Vertebral Artery
Velocity: N/V
Direction:

Right Vertebral Artery
Velocity: N/V
Direction:

Vertebral Artery



COMMENT: Dynamic ultrasound scanning of the neck was performed with carotid duplex (Doppler & B-Mode ultrasound) arterial analysis including color flow and spectral analysis; Impression: Normal bilateral carotid duplex ultrasound exam. Unable to obtain bilateral vertebral artery images due to patient body habitus.

Physicians Signature: _____



